

Foam Sclerotherapy

Concern

Visible varicose veins across left leg

Consultation

Assessment and duplex scan which confirmed that the visible veins were being fed by an incompetent main fed in the thigh

Treatments

Foam sclerotherapy was performed in the clinic with no anaesthesia required

Pre-procedure



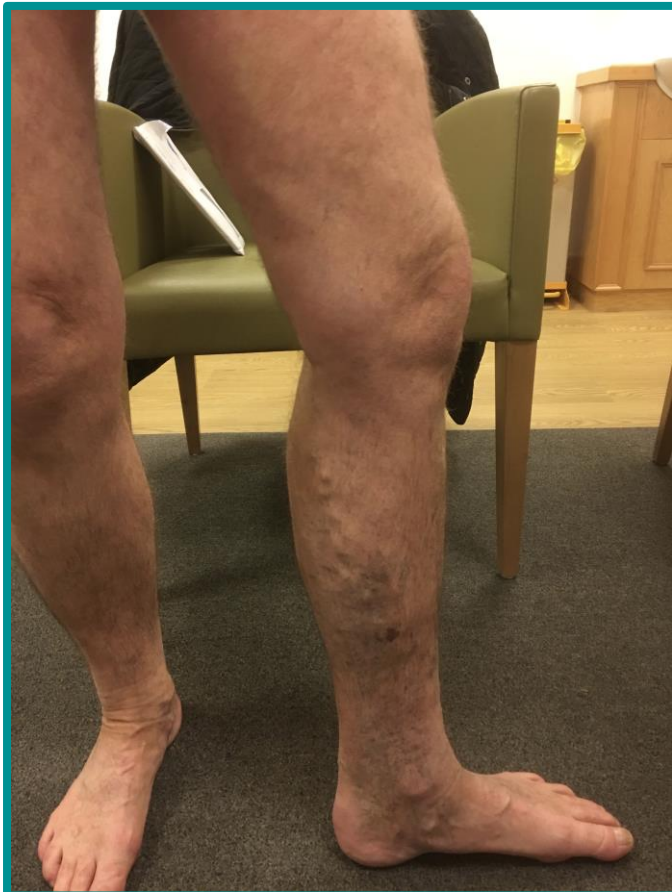

Eight weeks post-procedure

