

Clarivein and Foam Sclerotherapy

Concern

Visible varicose veins to the left leg that were causing symptoms

Consultation

Assessment and duplex ultrasound which confirmed that the visible veins were being fed by an incompetent main vein in the thigh on the left

Treatment

Clarivein catheter and foam sclerotherapy.
Some lumpiness and staining are noted over the treated veins which will settle. Complete symptom relief.

Pre-



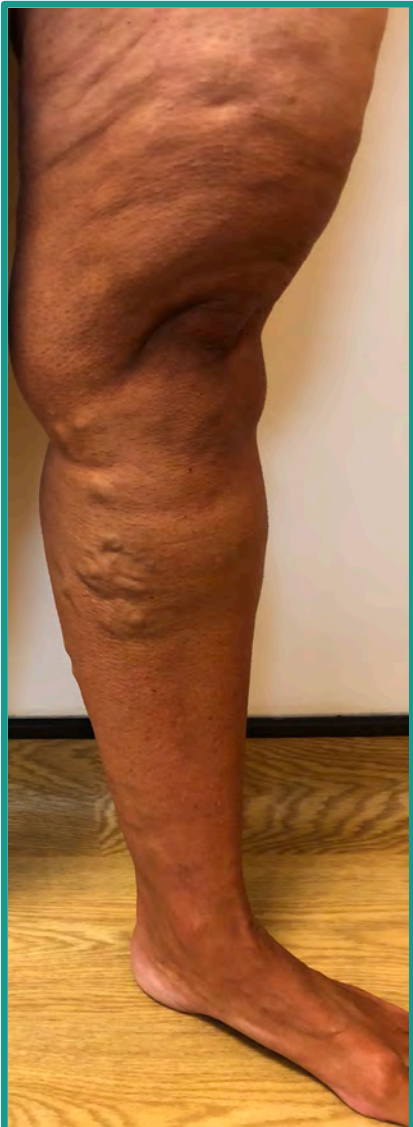

Six weeks



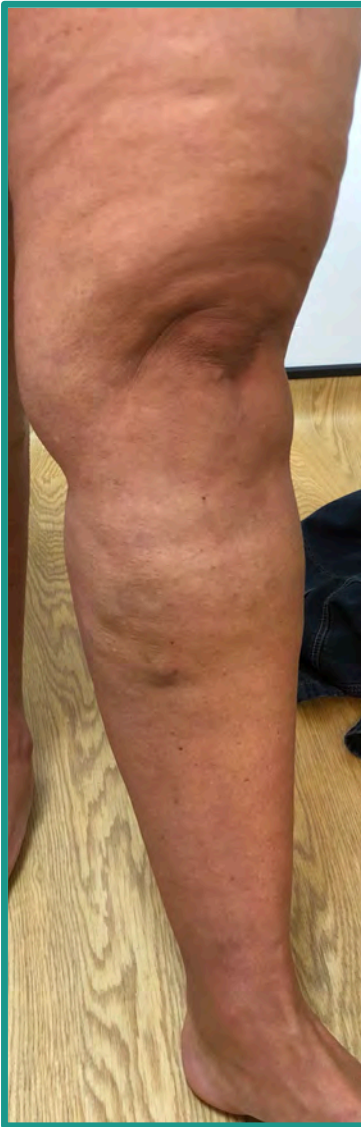

Six months

