

Clarivein and Foam Sclerotherapy

Concern

Visible varicose veins to the right leg that were causing symptoms

Consultation

Assessment and duplex ultrasound which confirmed that the visible veins were being fed by an incompetent main vein in the thigh on the right

Treatment

Clarivein catheter and foam sclerotherapy.

Some lumpiness is visible. This will settle over a few months.

Complete symptom relief.

Pre-



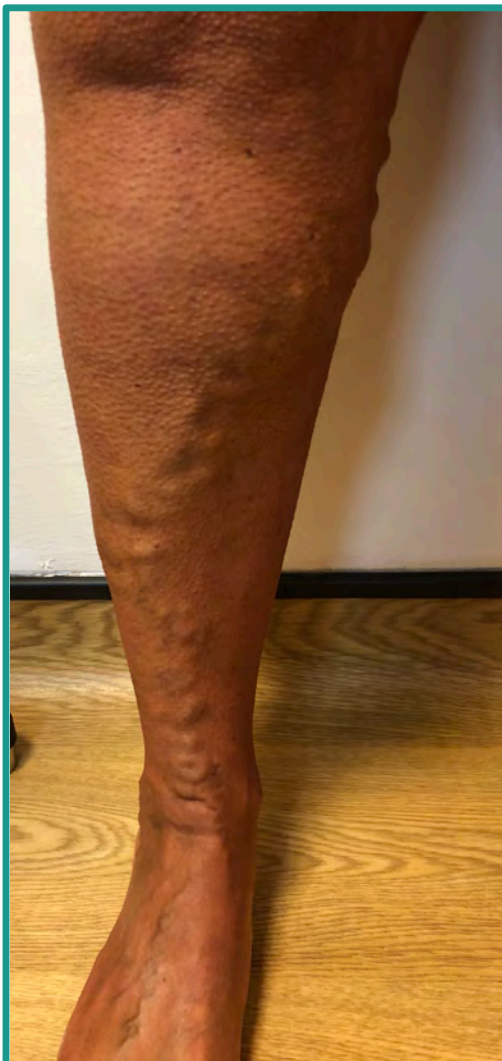

Six weeks

